# الكريات البيض

# Neutrophil



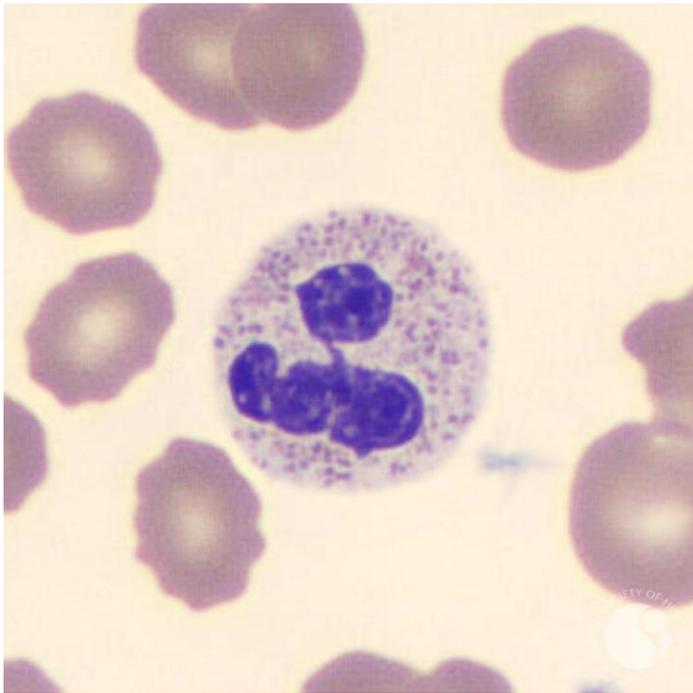

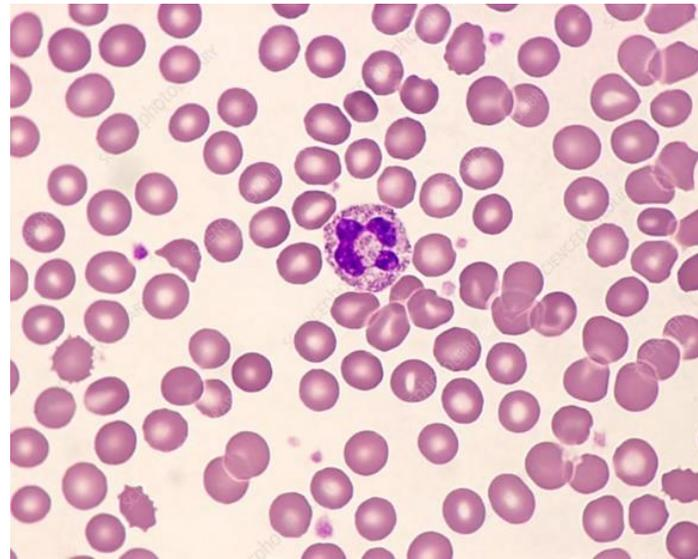

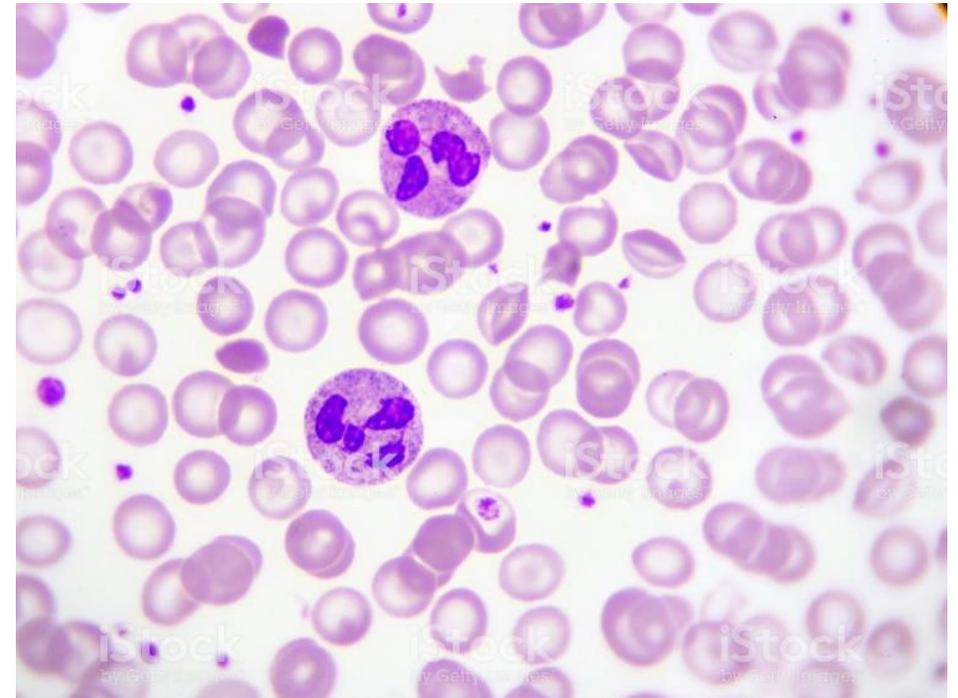

# Eosinophil



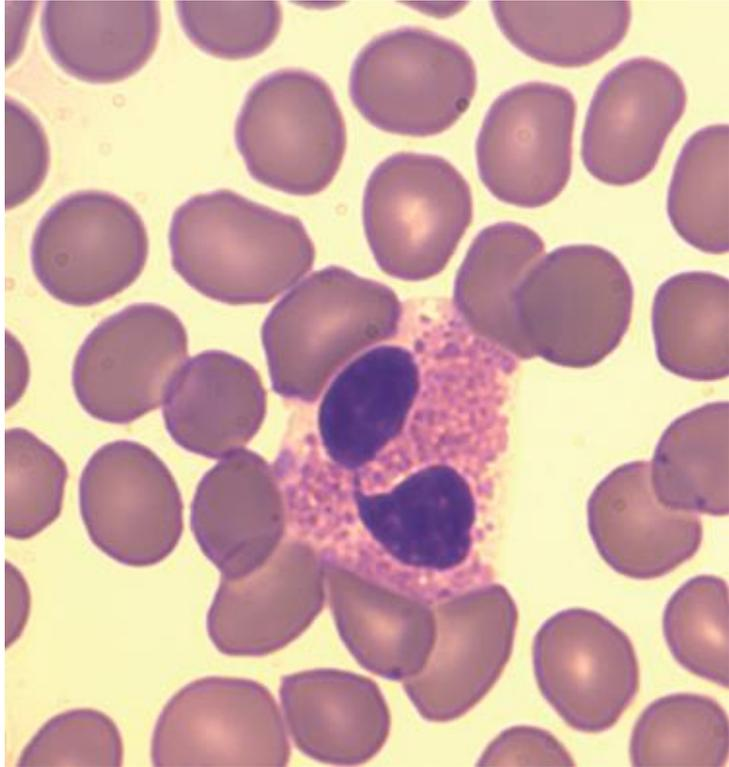

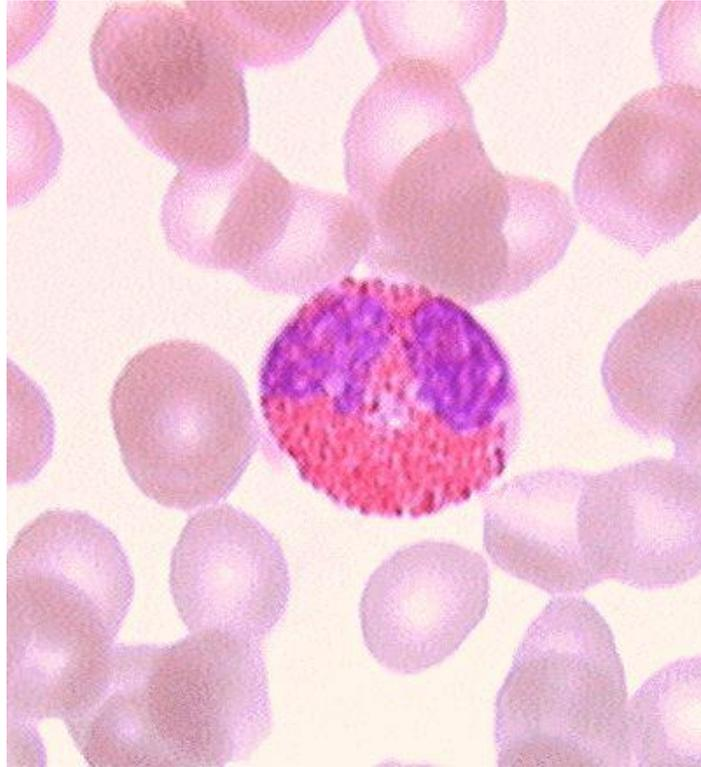

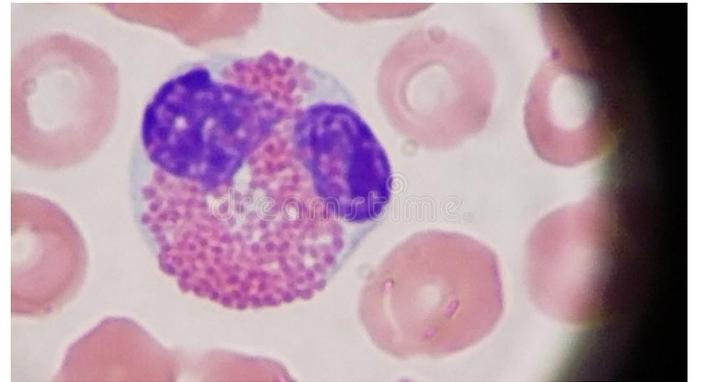

# Basophil



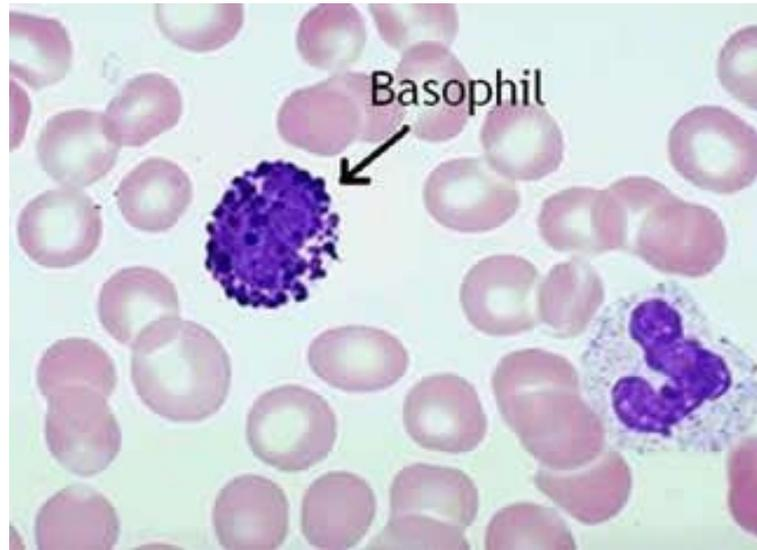

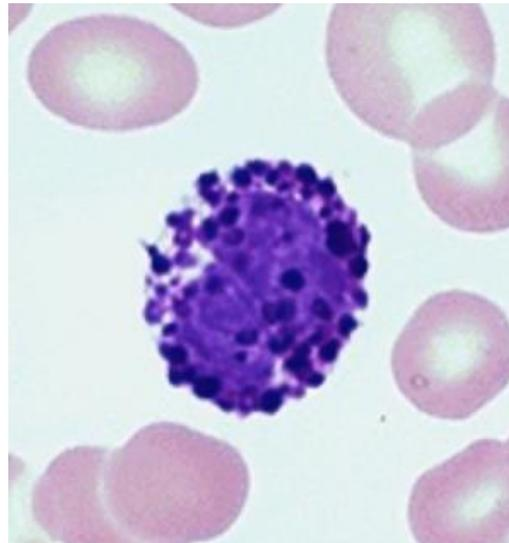

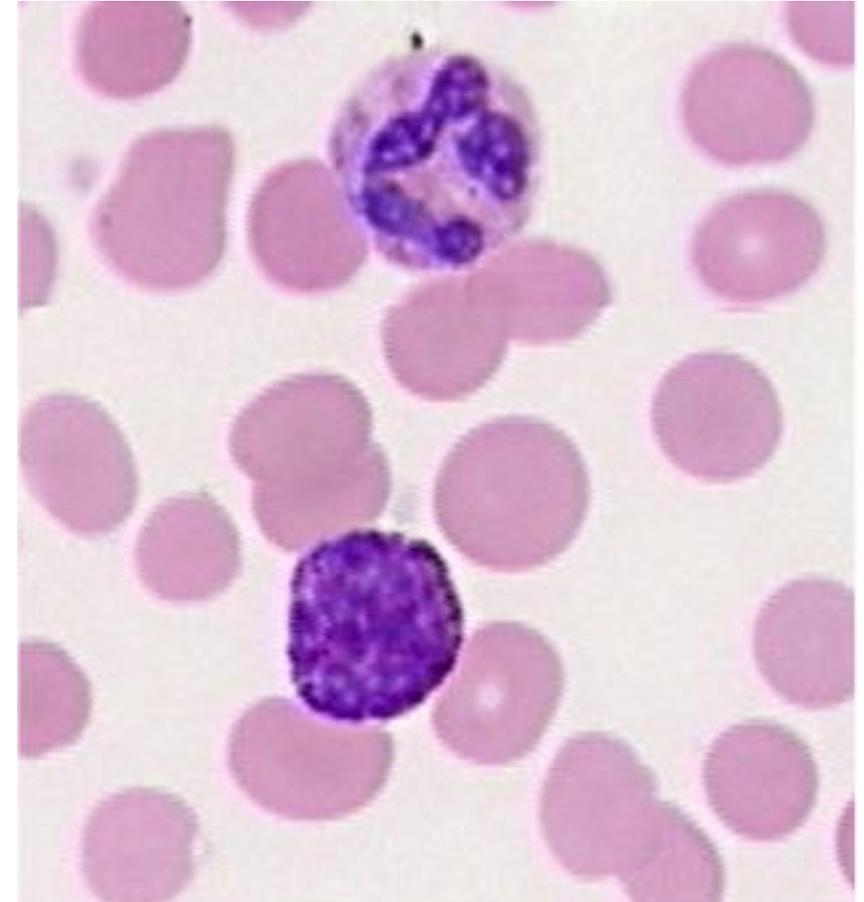

# Lymphocyte



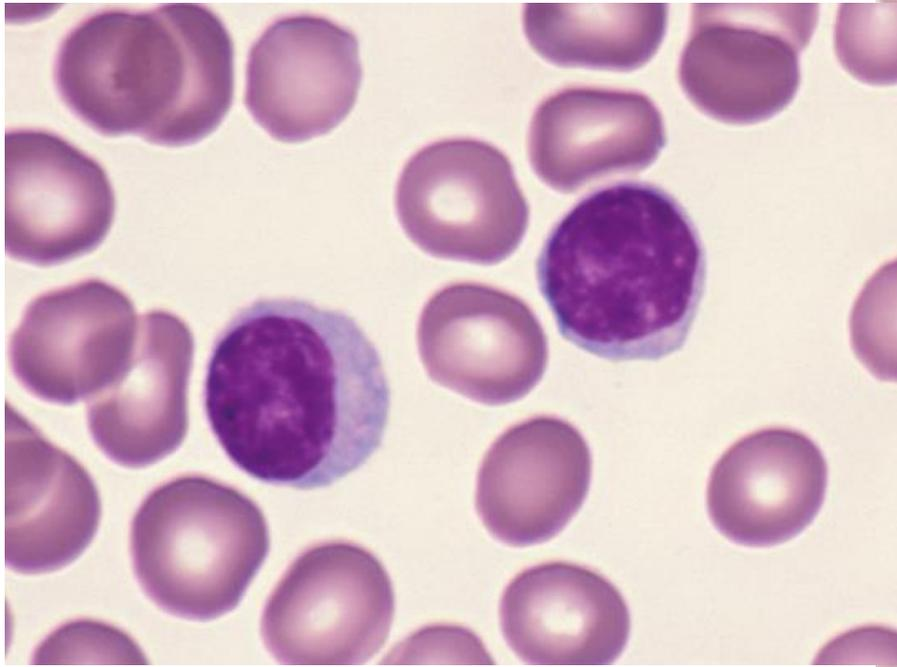

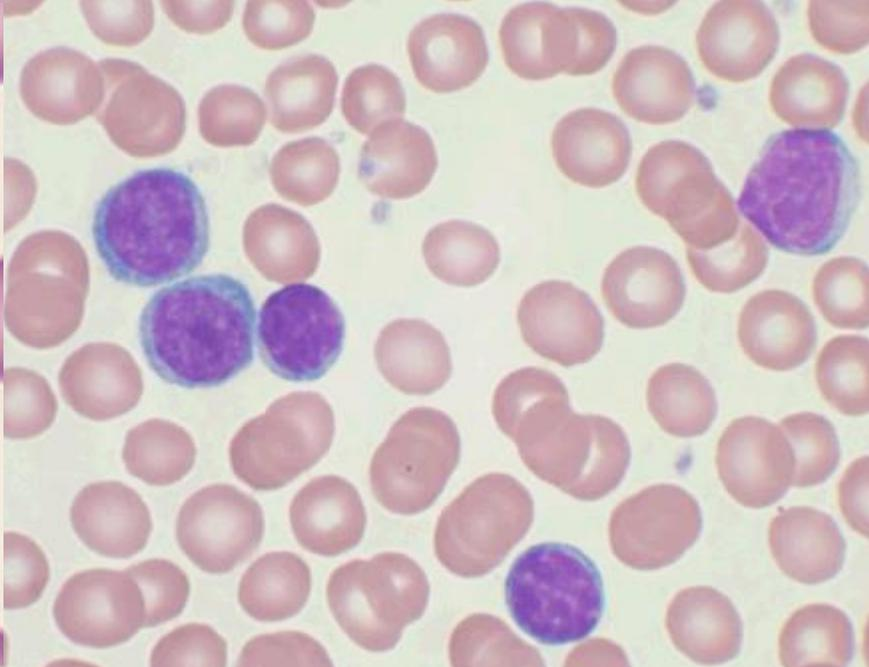

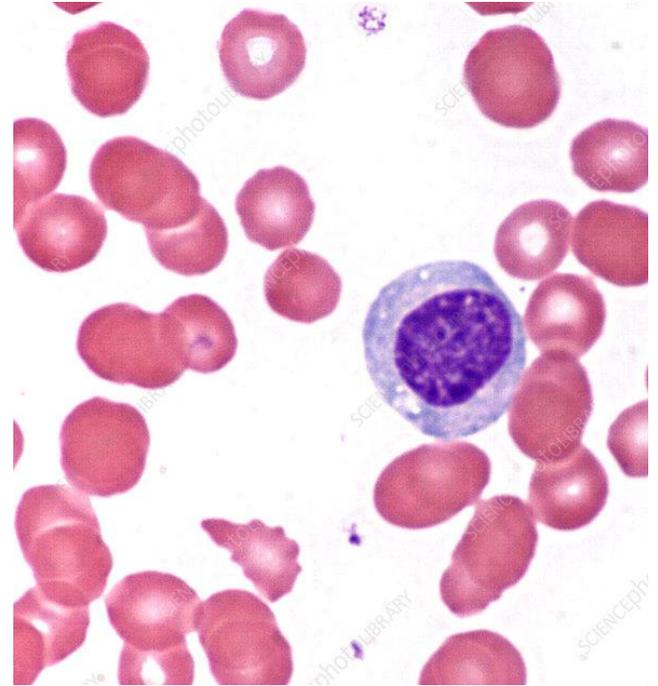

# Monocyte



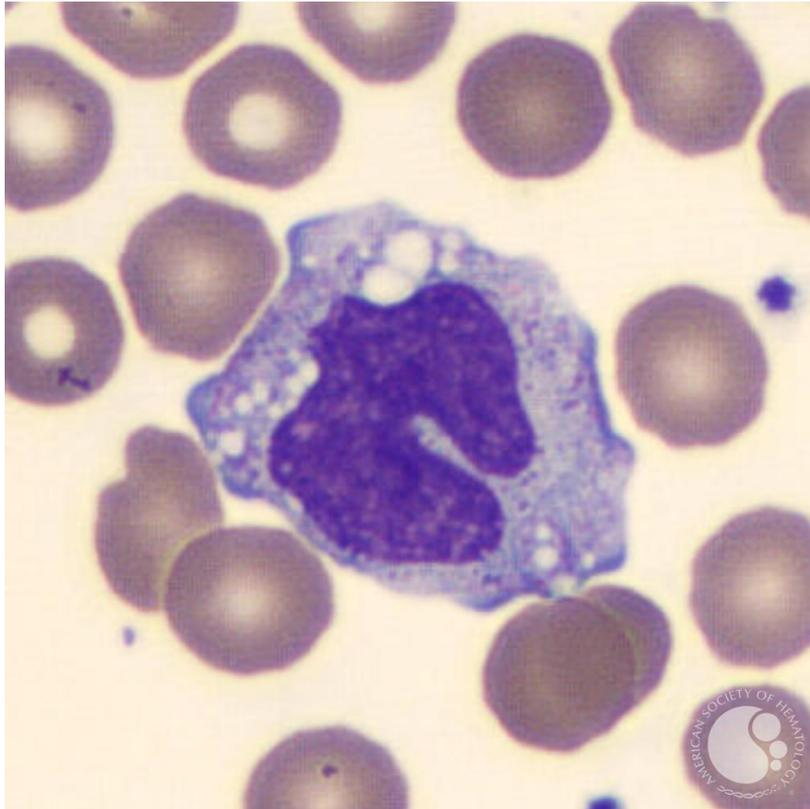

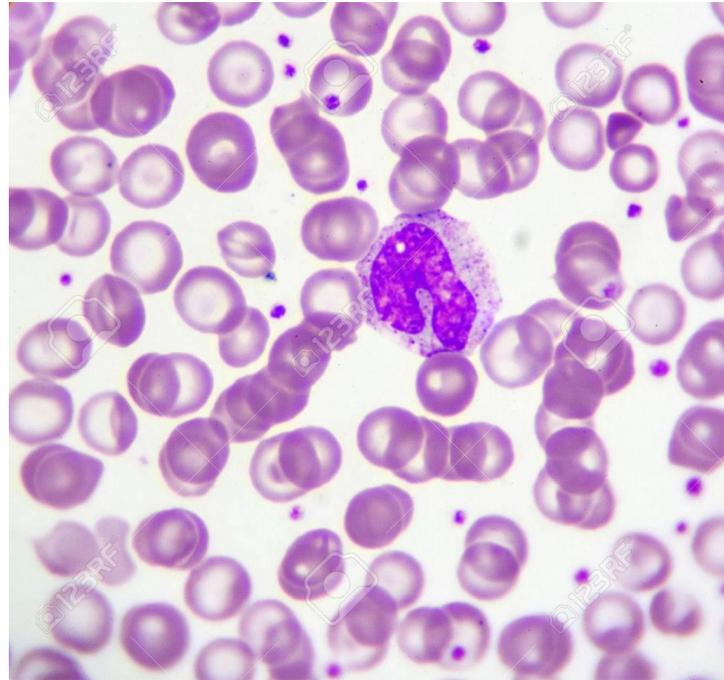

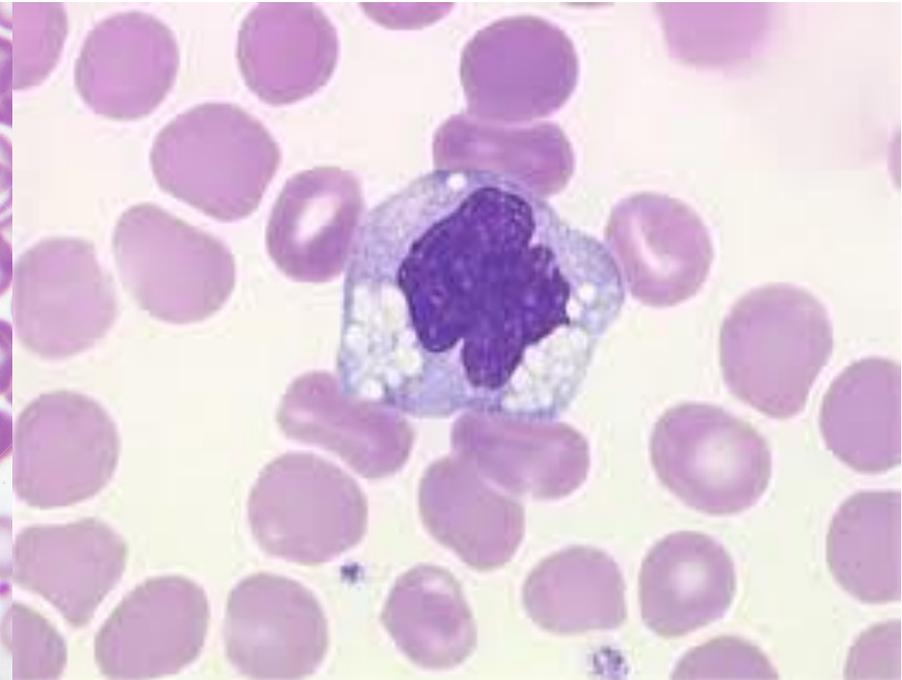

# زيادة التفصص

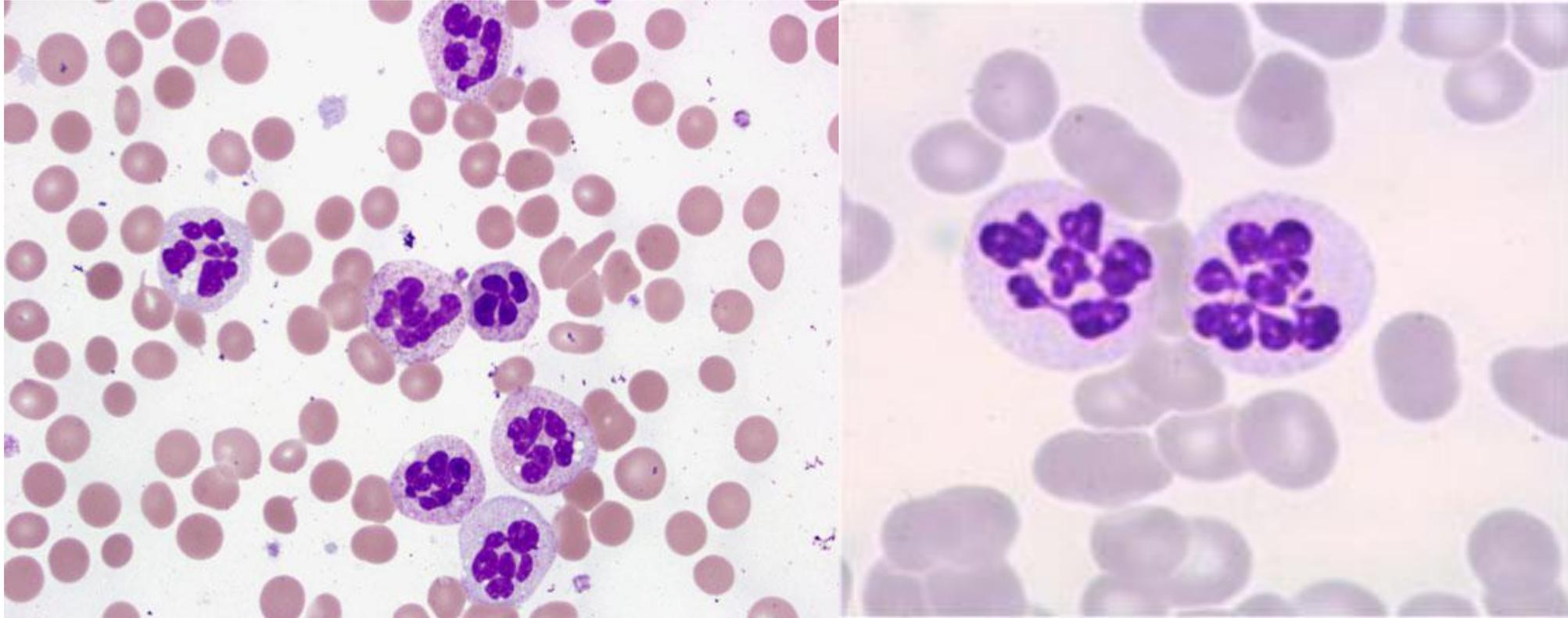

# نقص التفصص

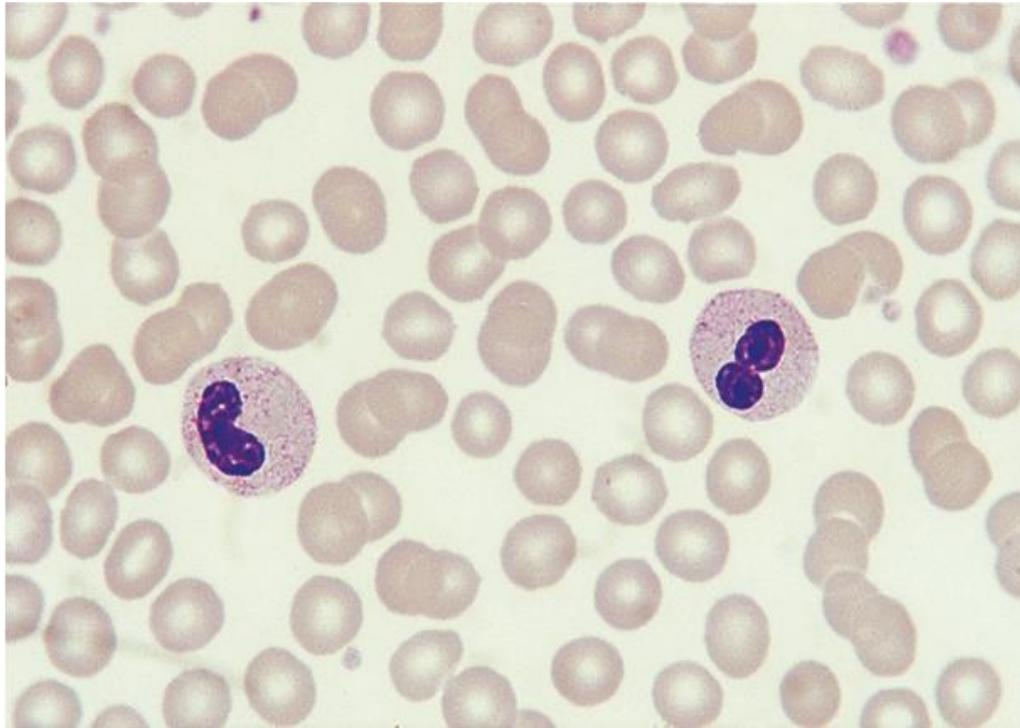

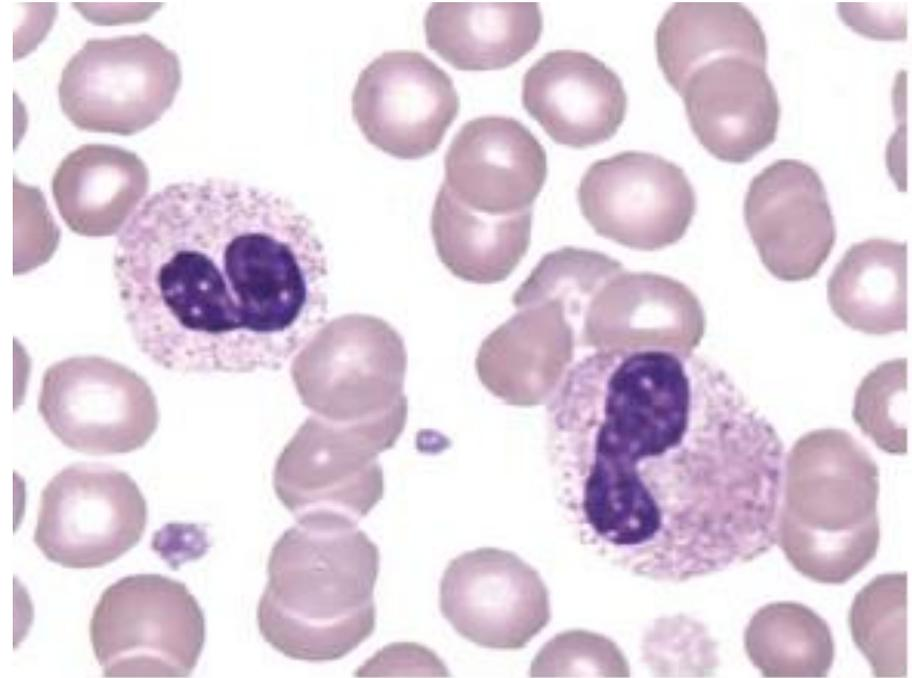

# الكريات الحمر

# الكريات الحلقية



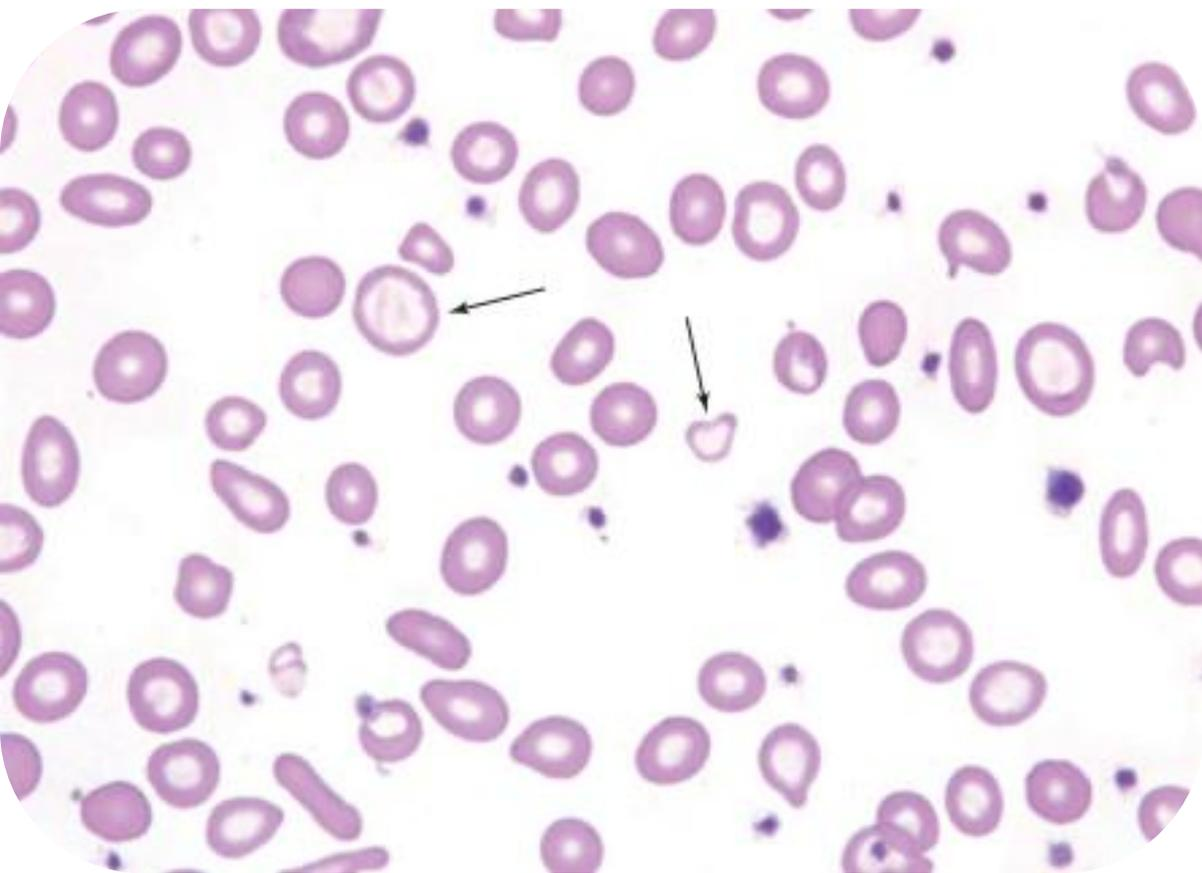

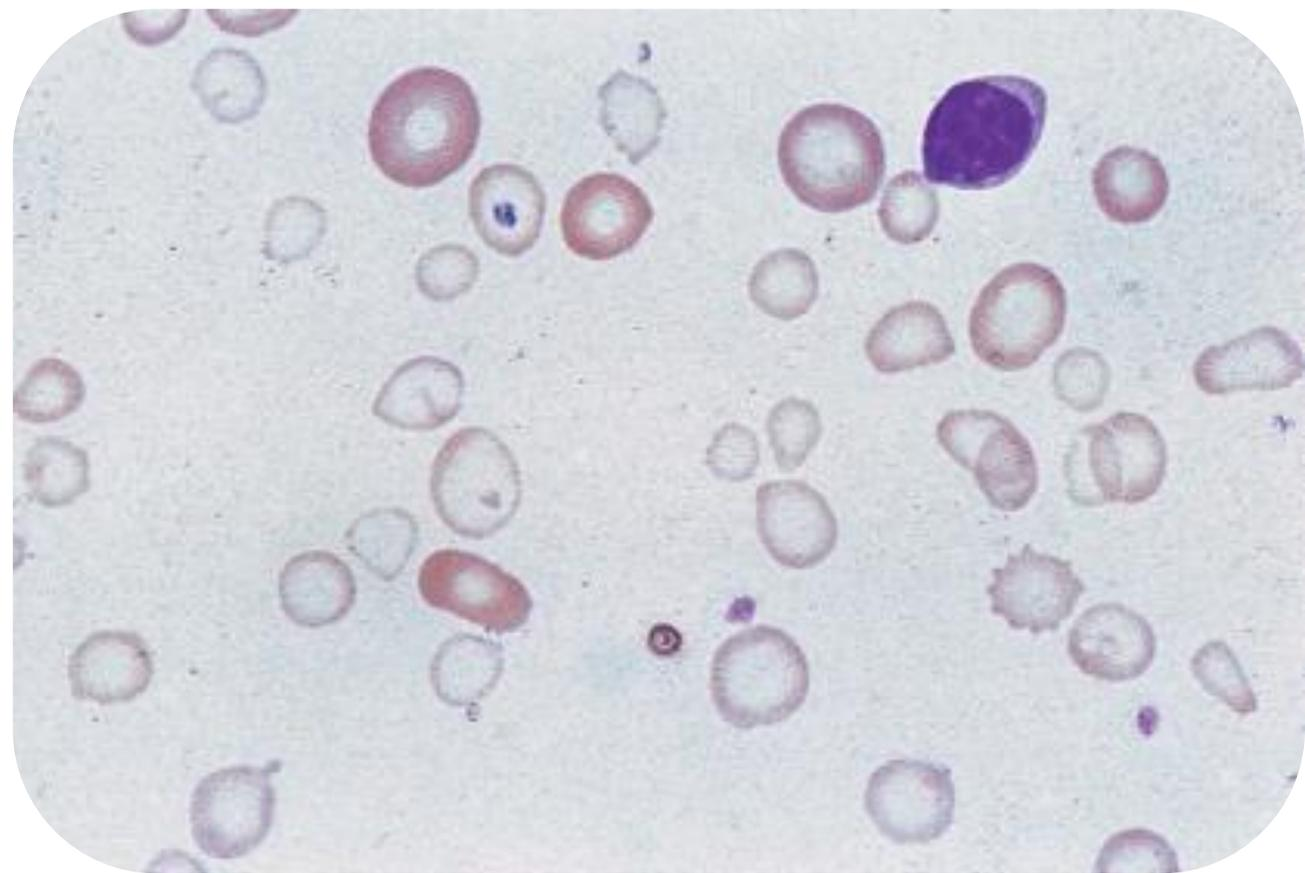

# الكريات الهدفية



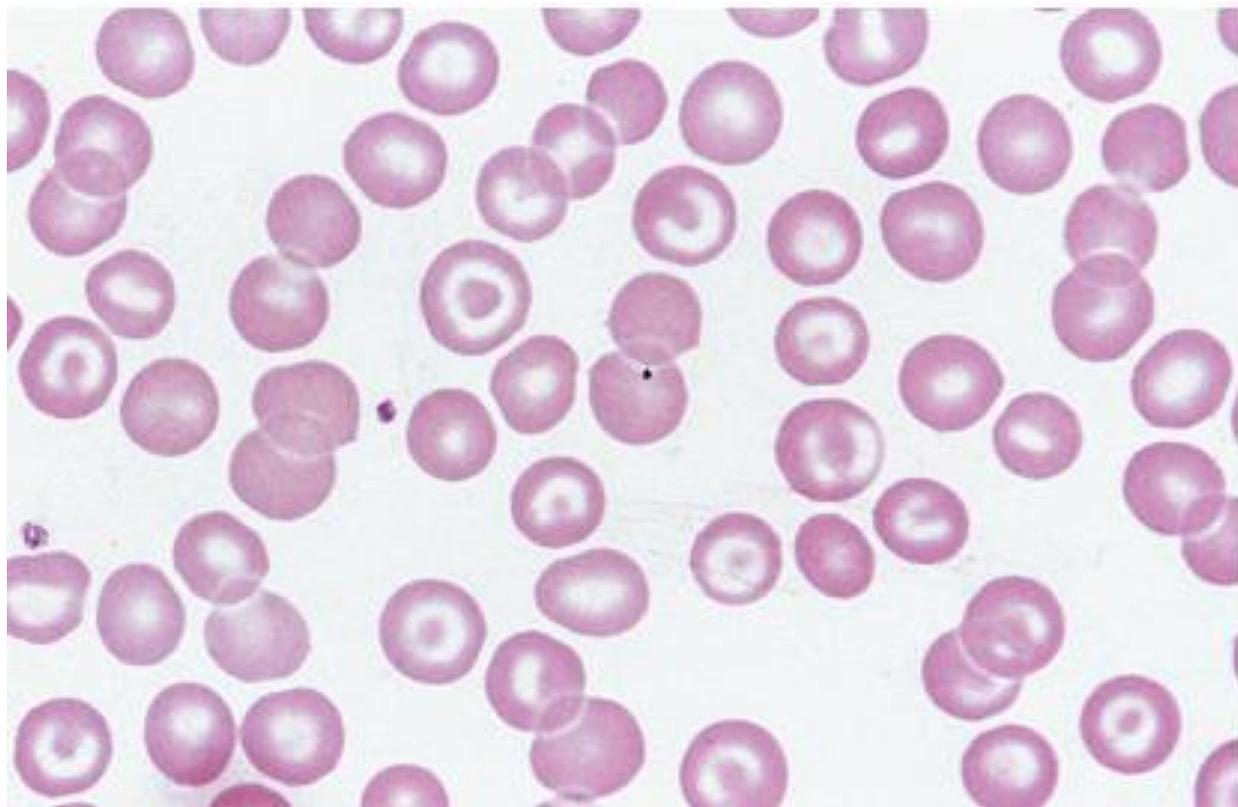

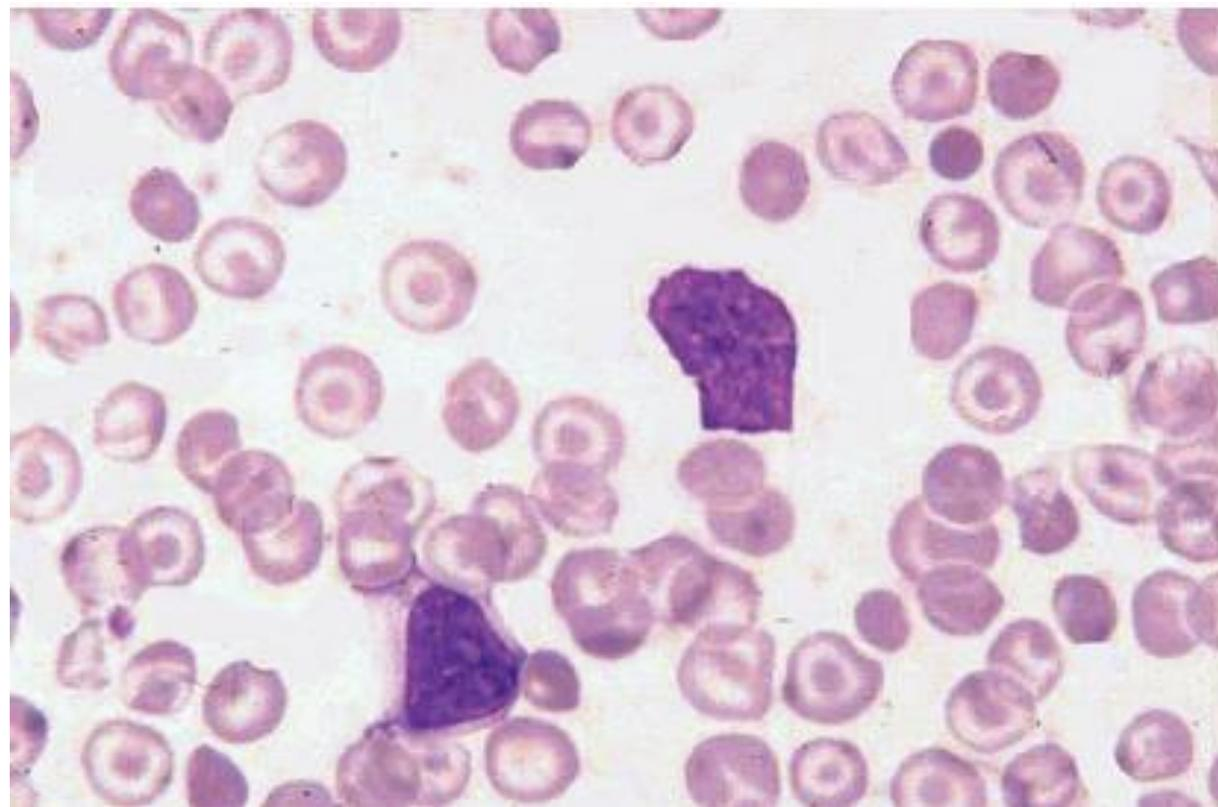

# الكريات البيضوية



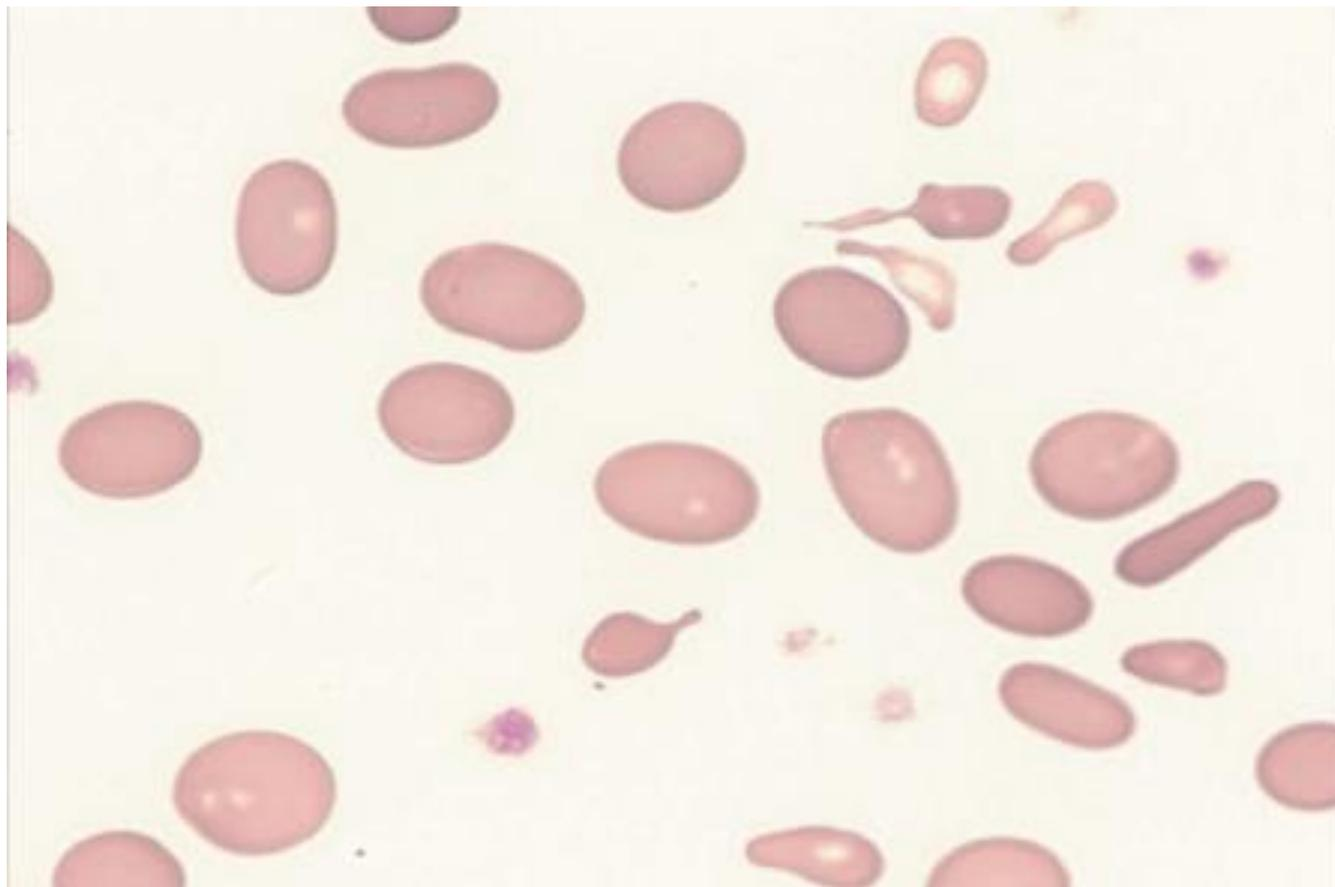

# الكريات الدمعية



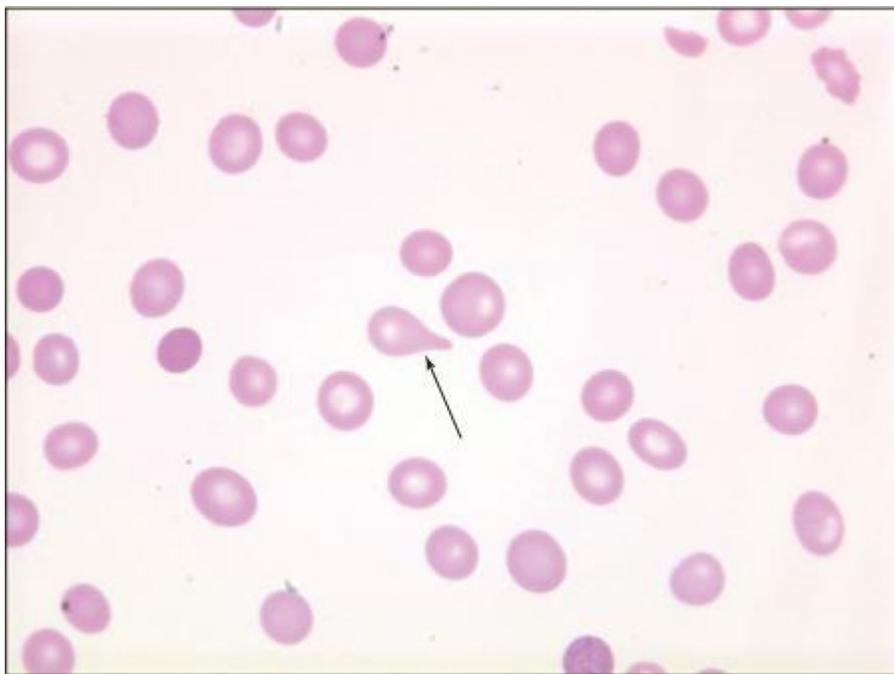

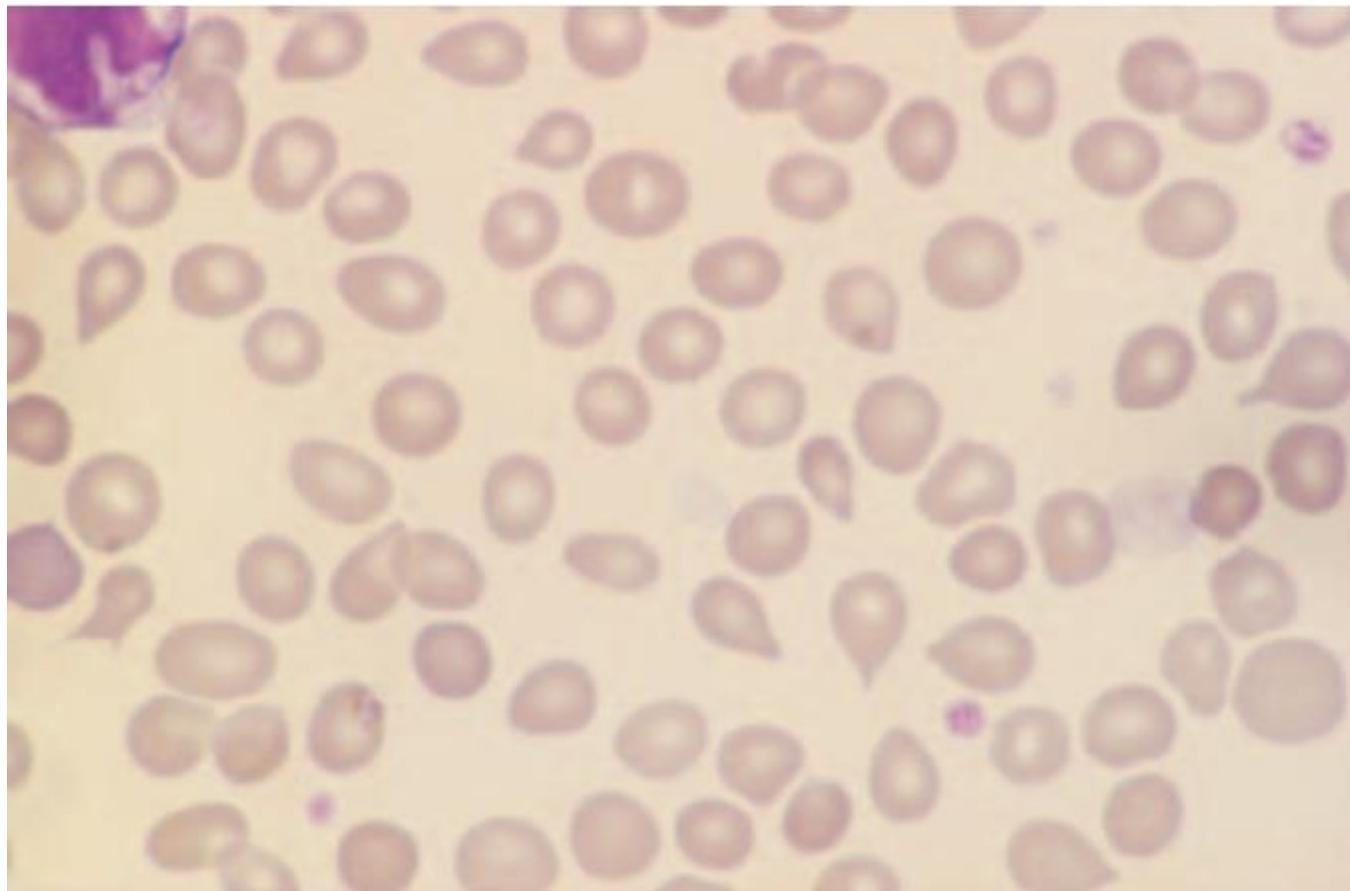

# Spherocyte الخلايا المكورة



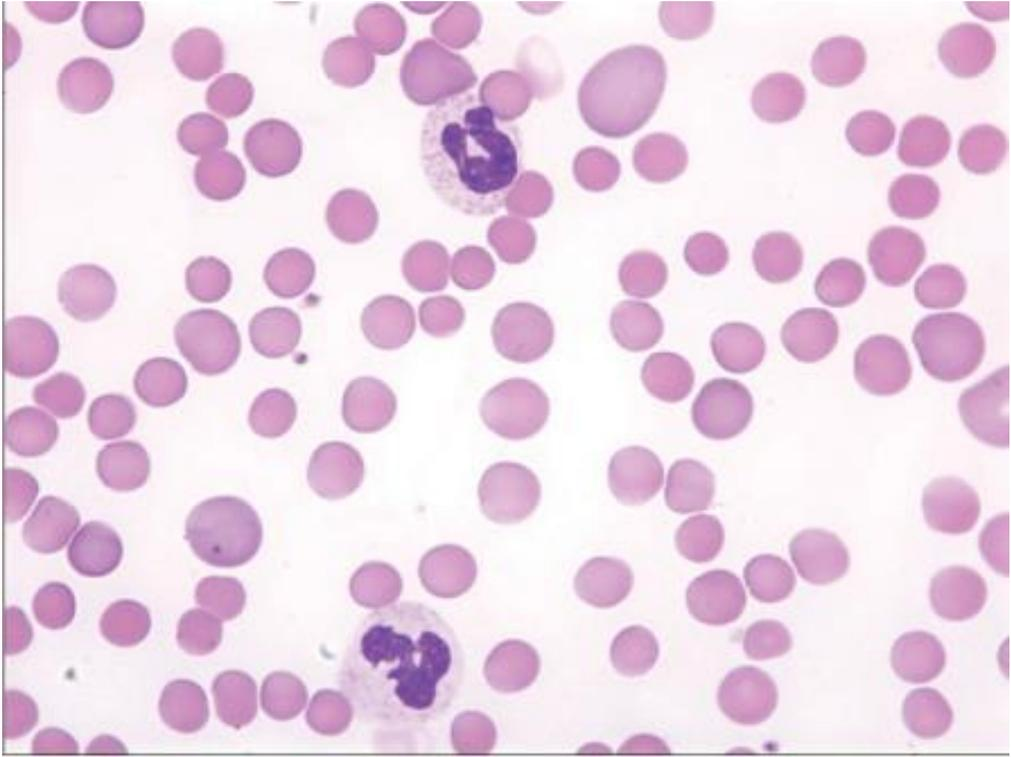

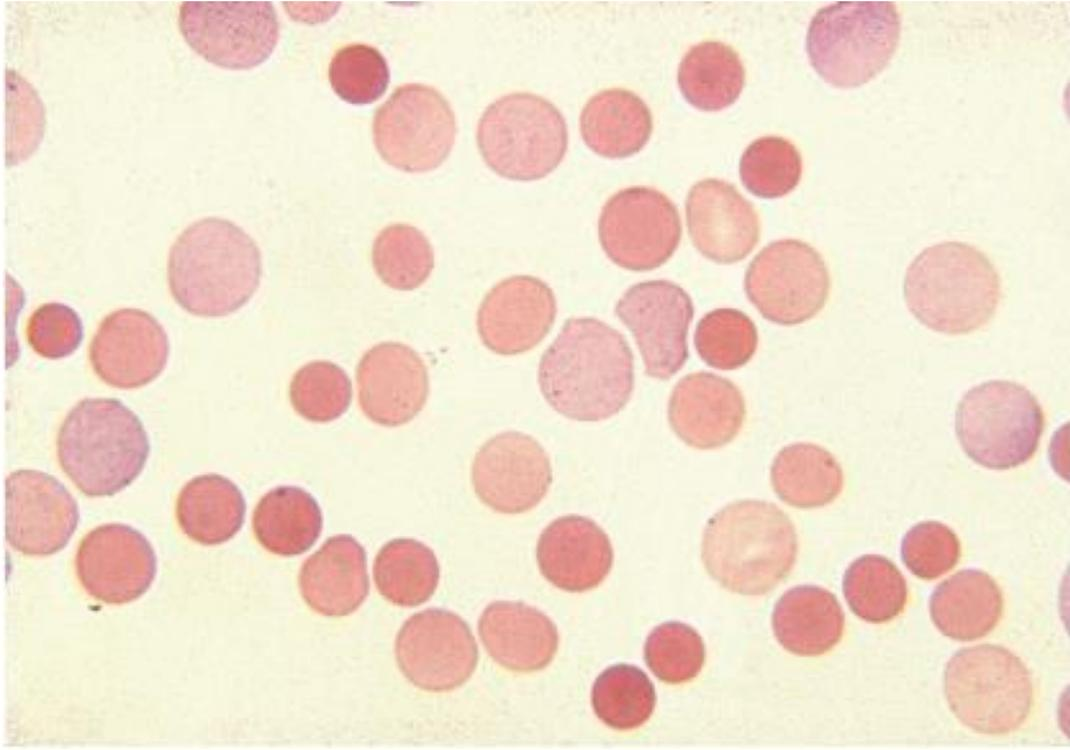

# الكريات المنجلية



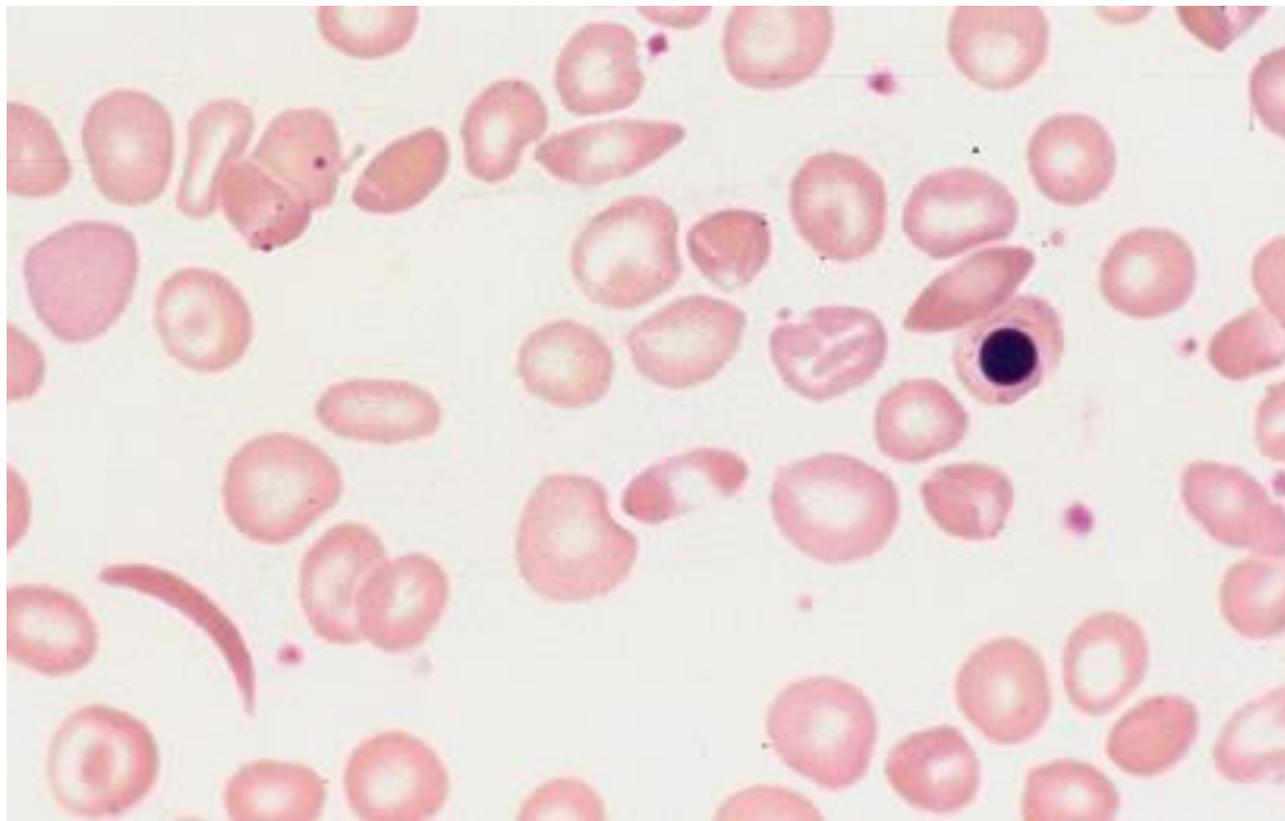

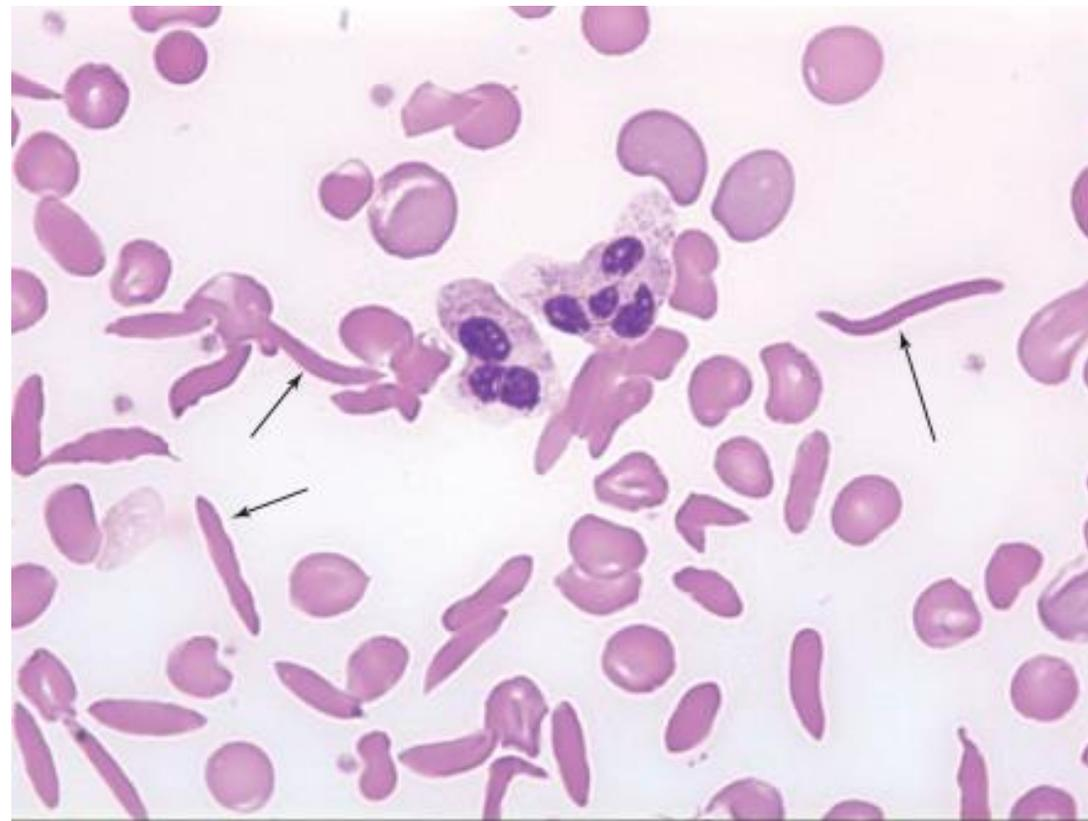

# الخلايا المجزأة

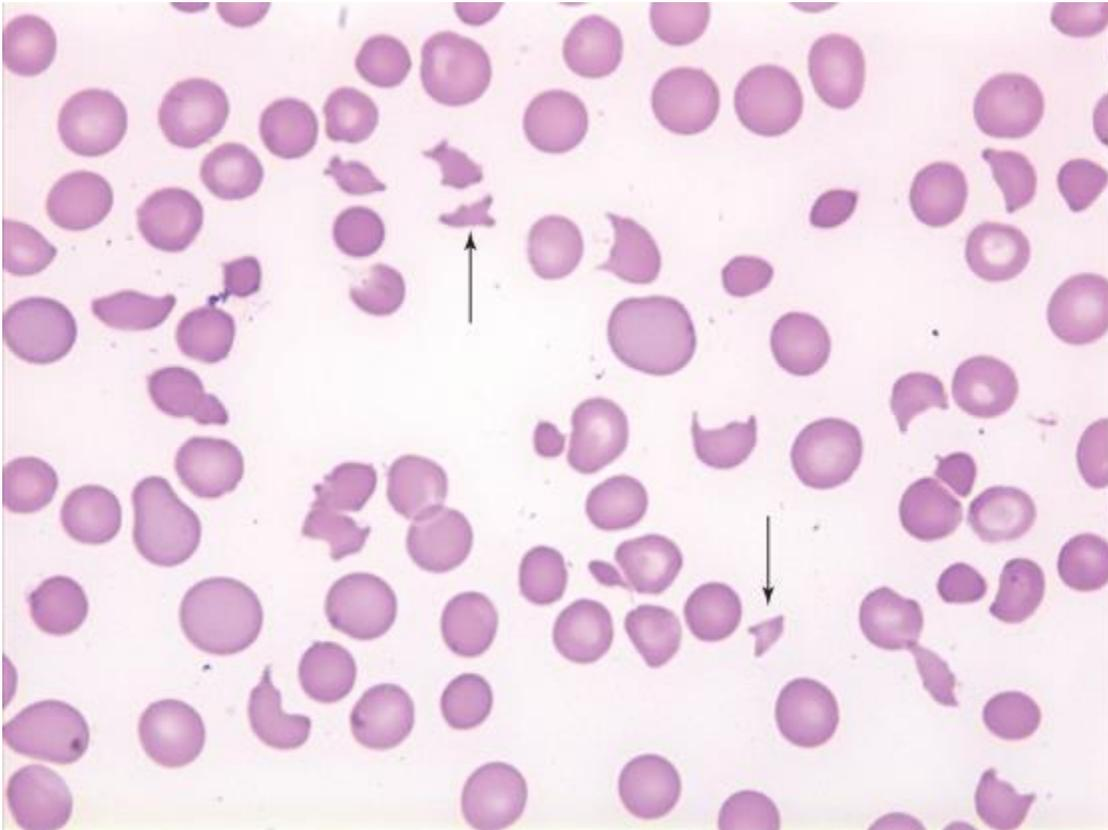

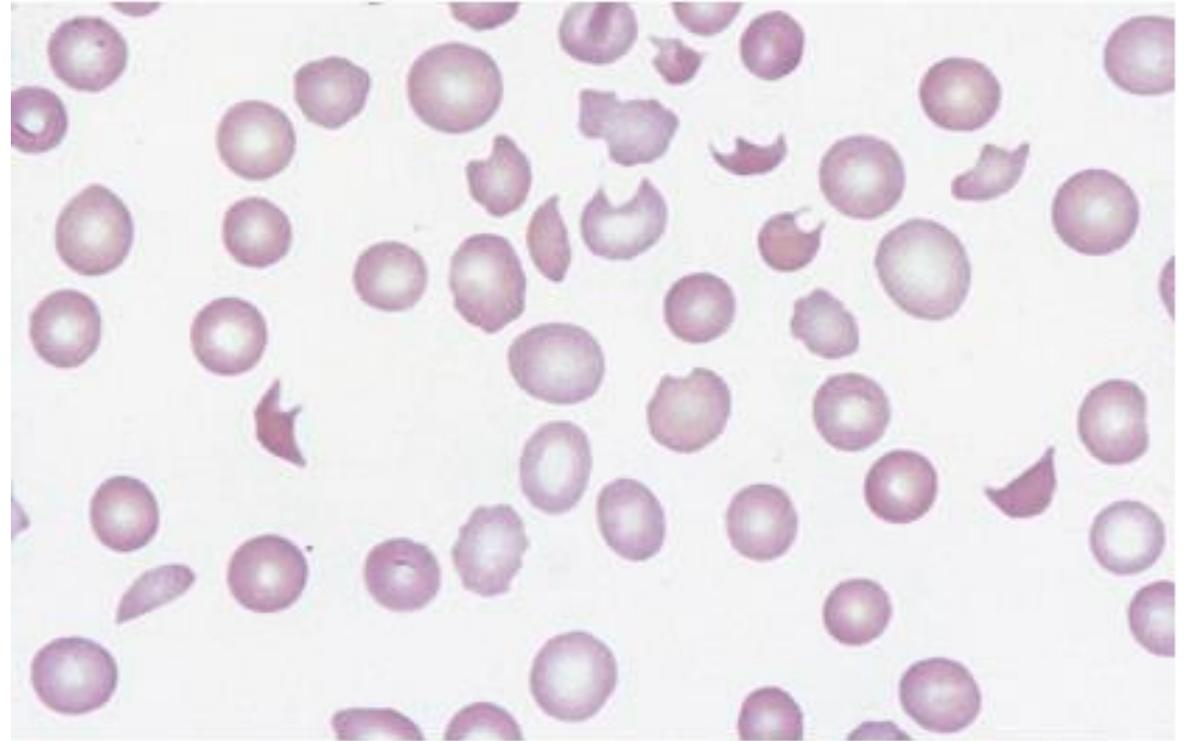

# الكريات النفاطية



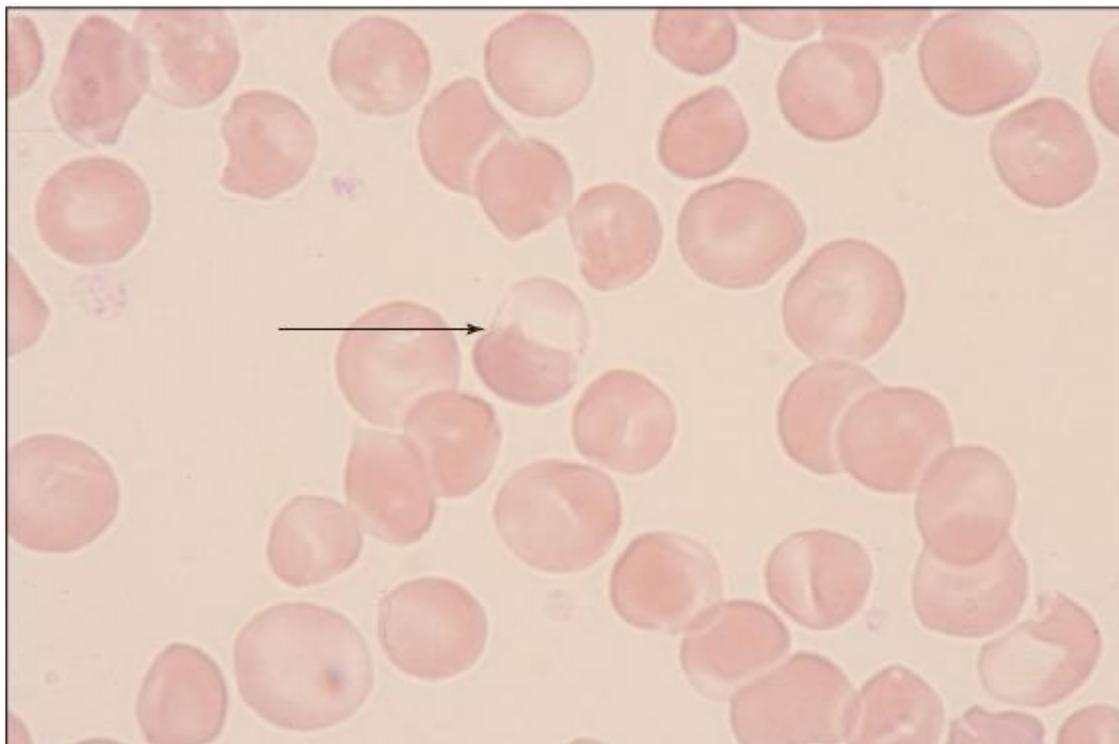

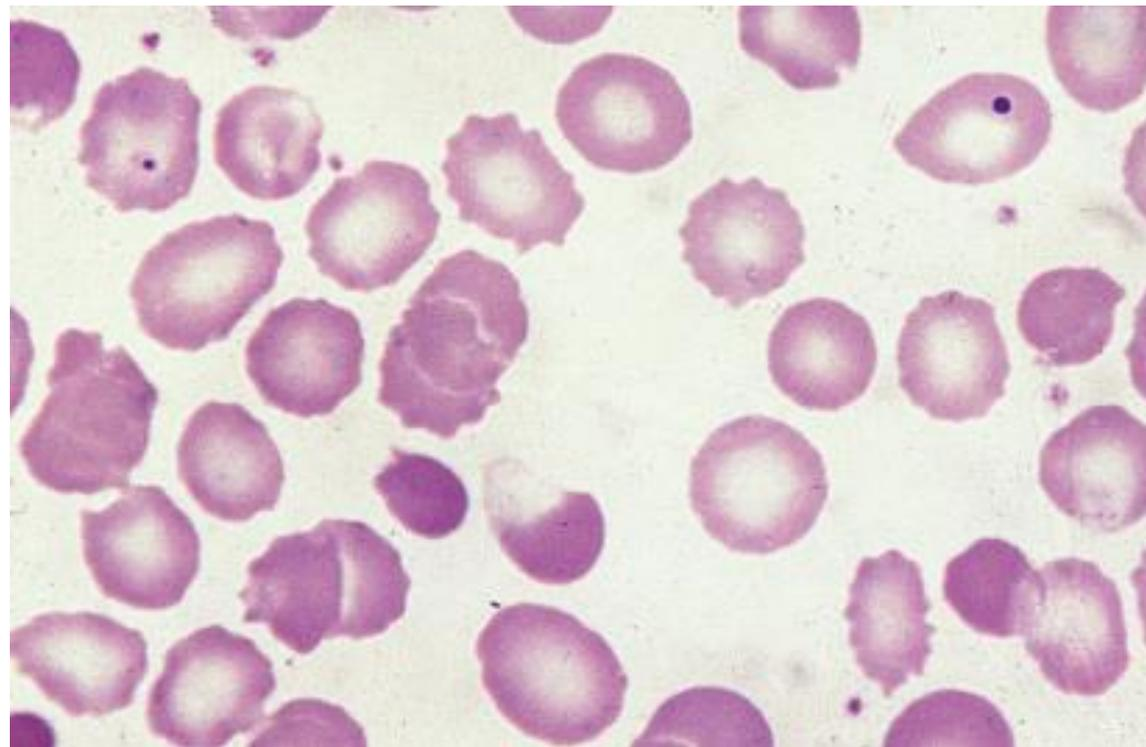

# المكتتفات في الكريات الحمر بتلوين رومانوفسكي

# الترقط القاعدي

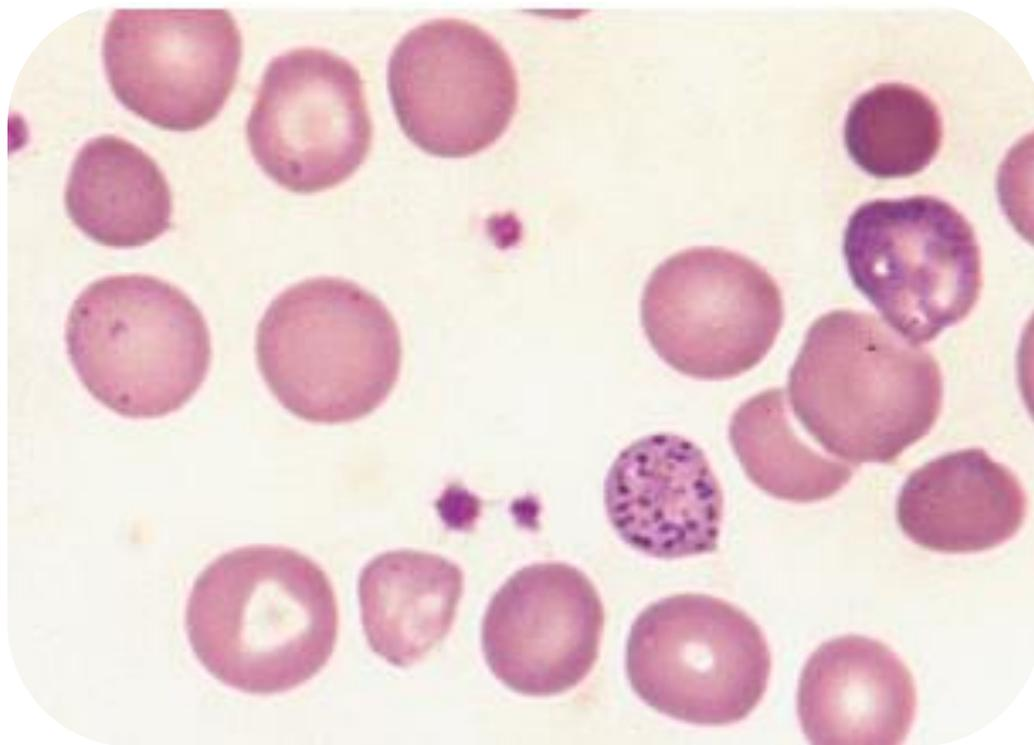

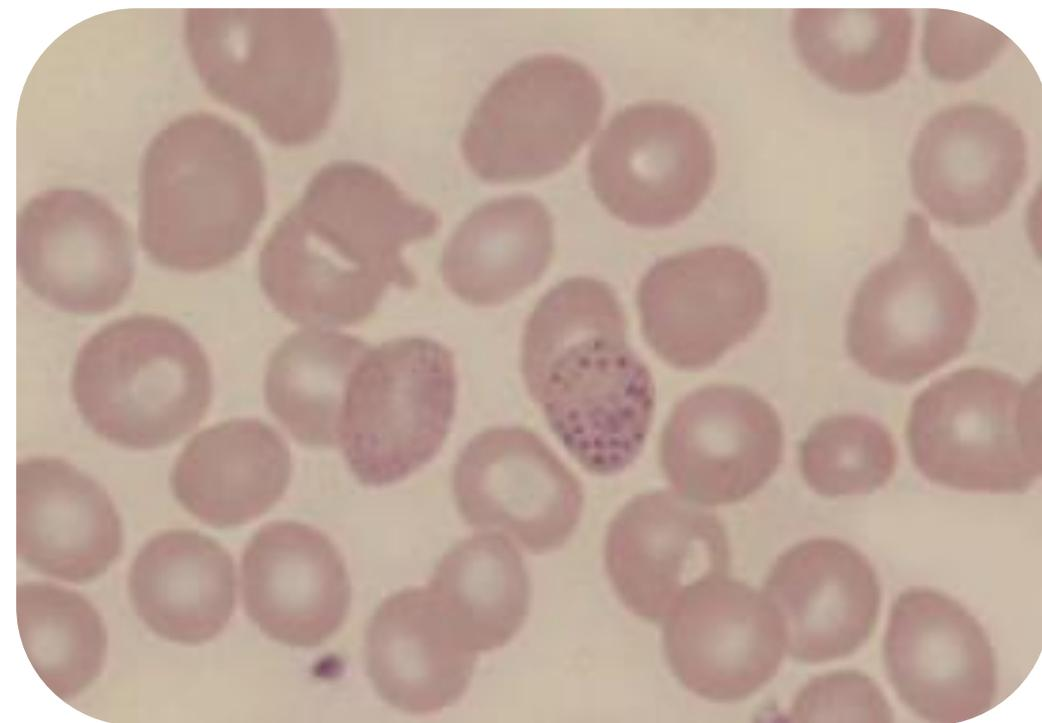

# المكتنفات في الكريات الحمر بتلوين فوق الحيوي

# الشبيكات



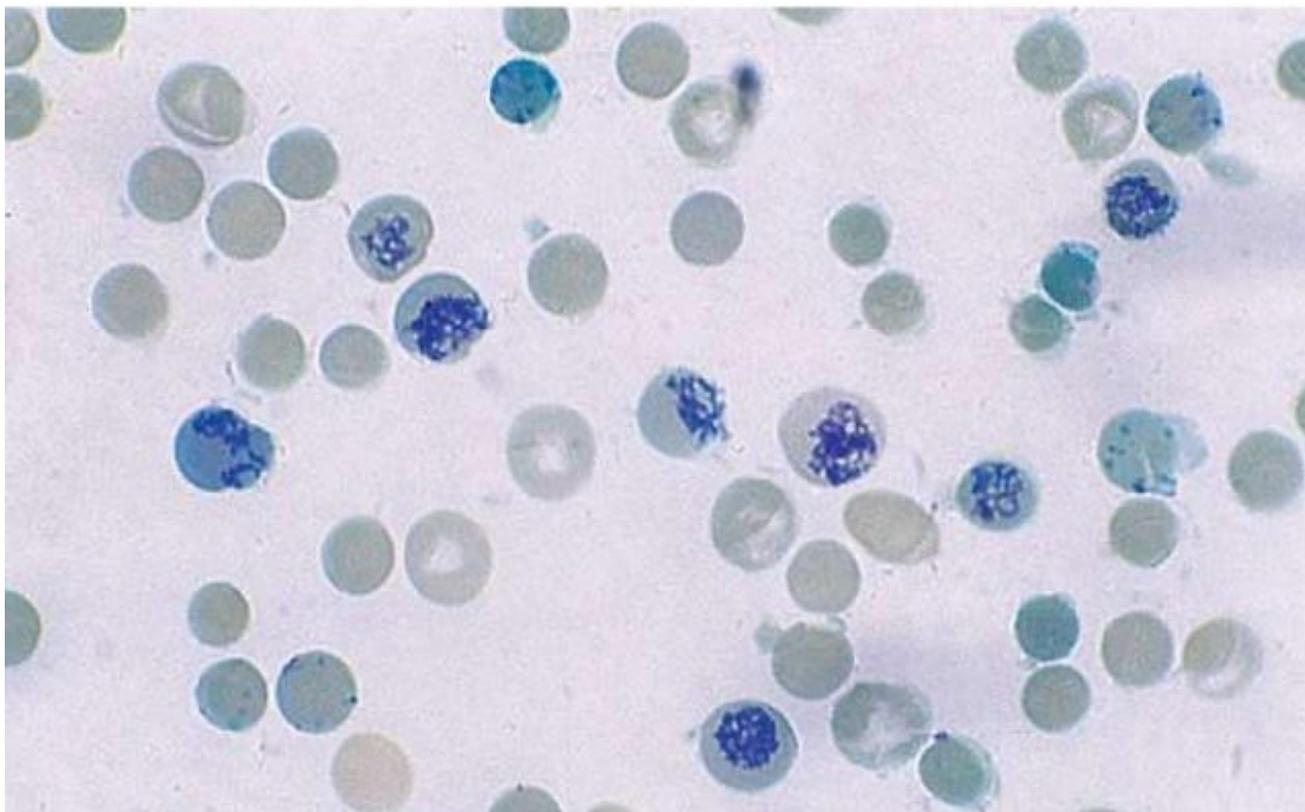

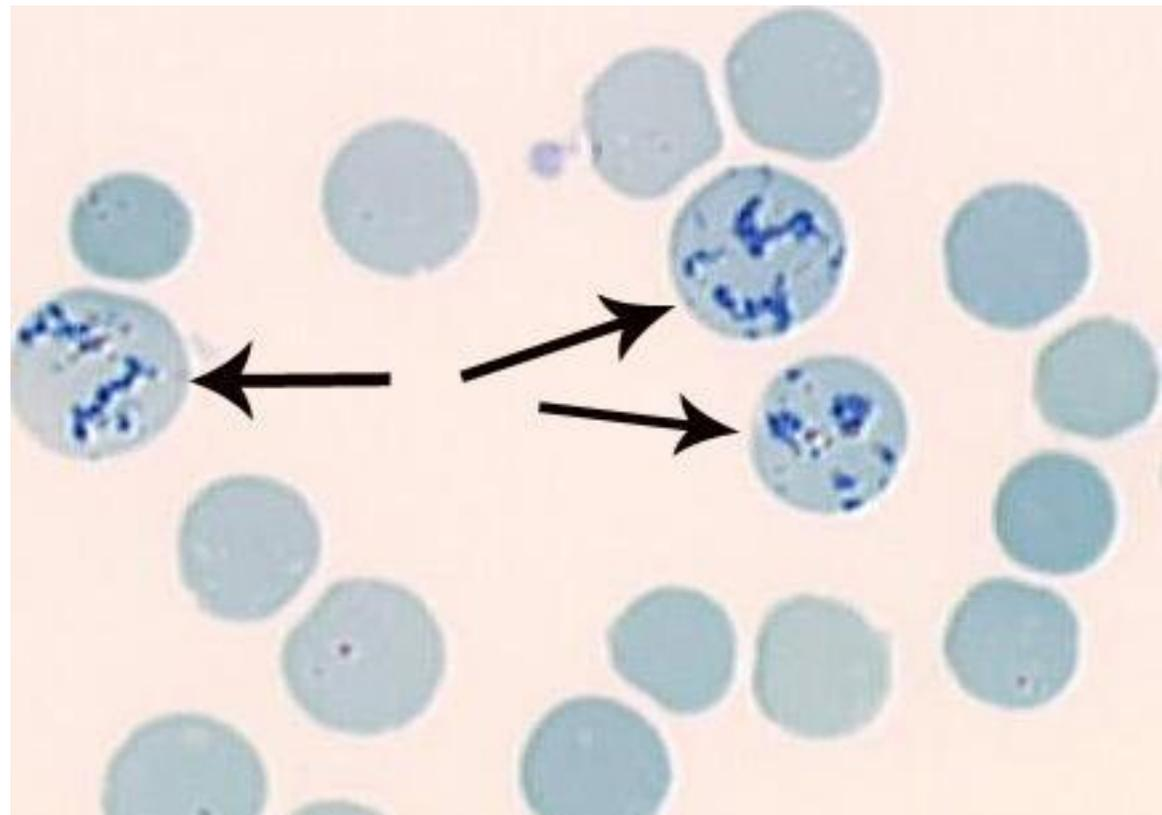

# اجسام هاینز



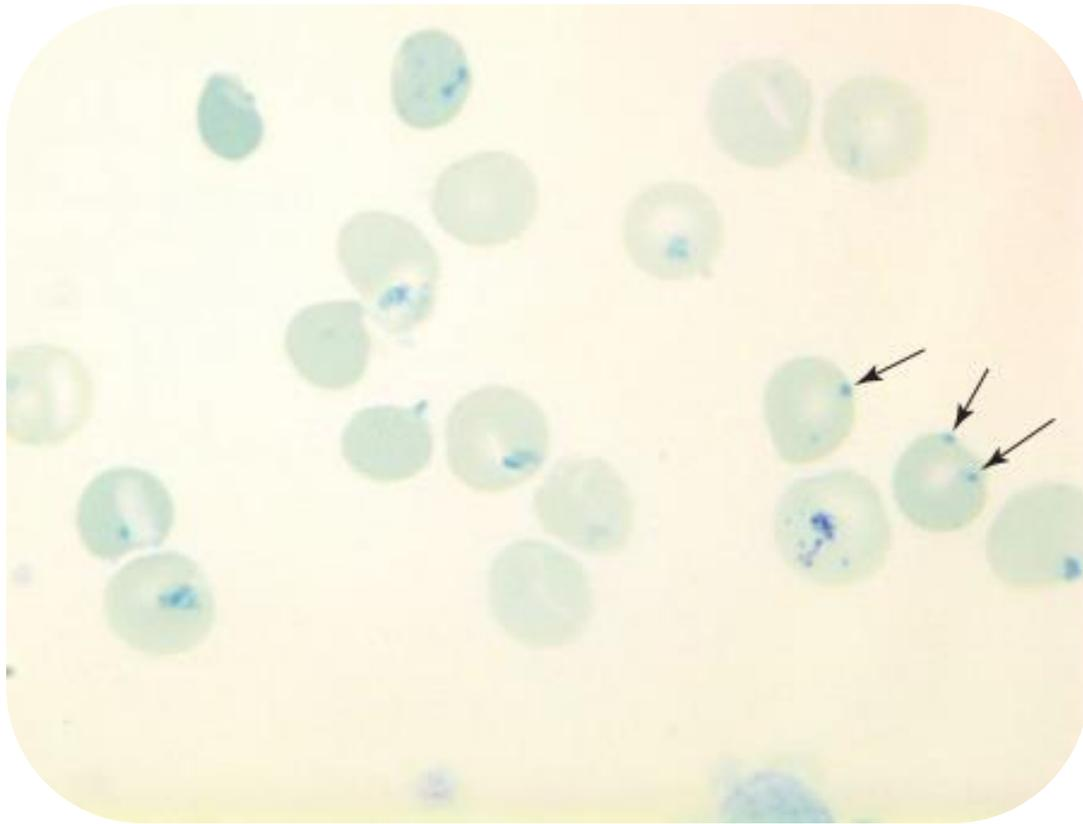

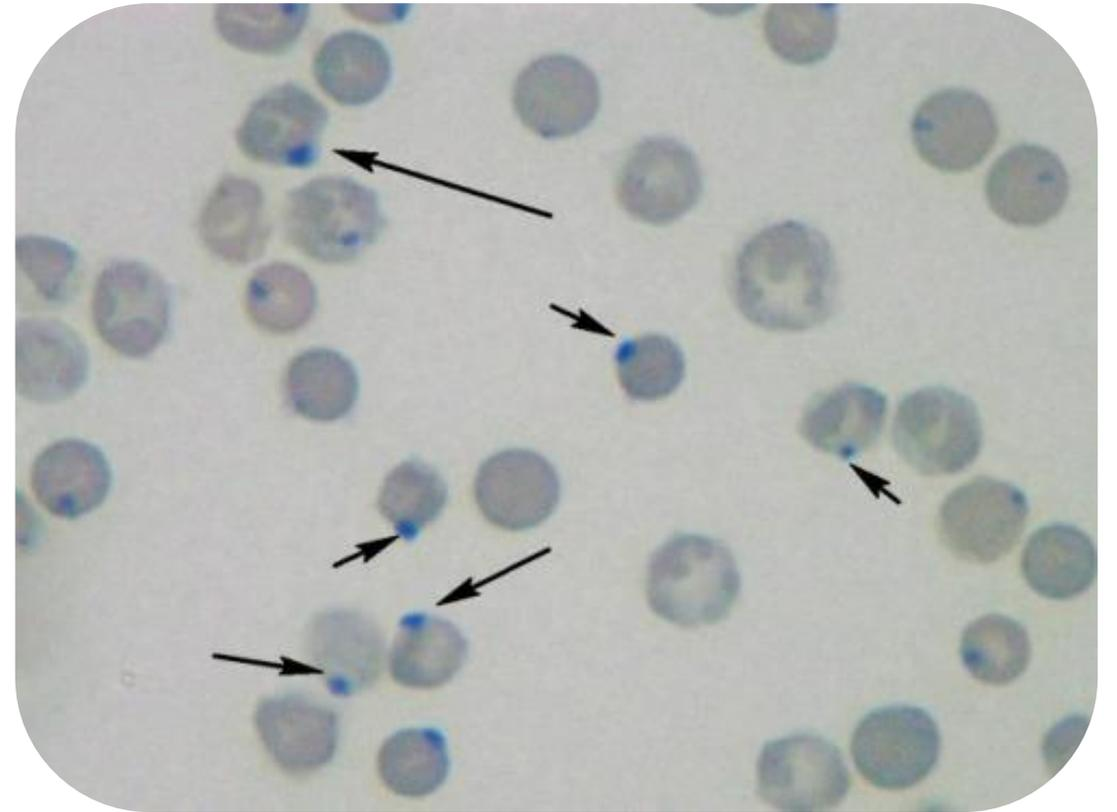

# H الخضاب

